© Todd Shewman & Dr. Peter Konrad



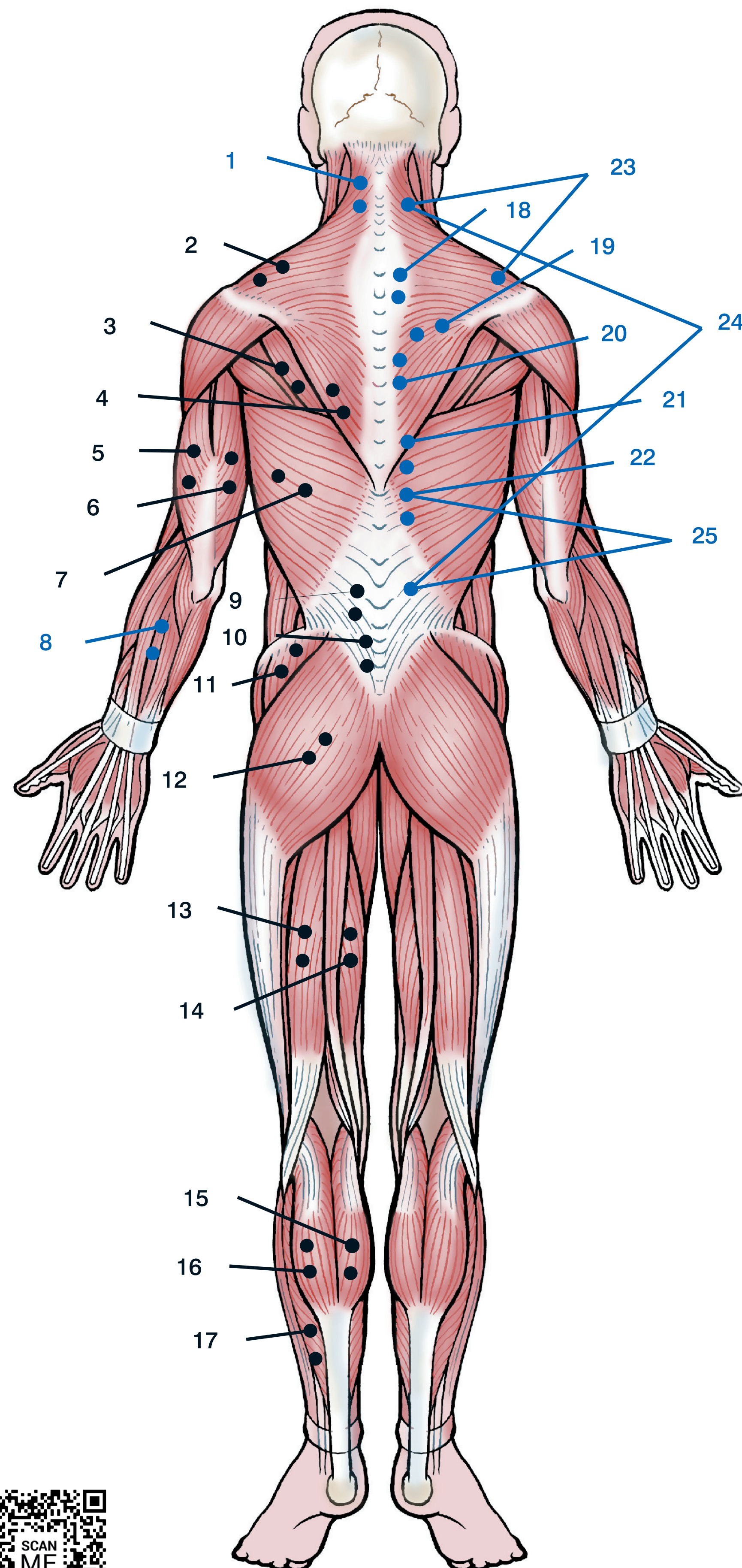

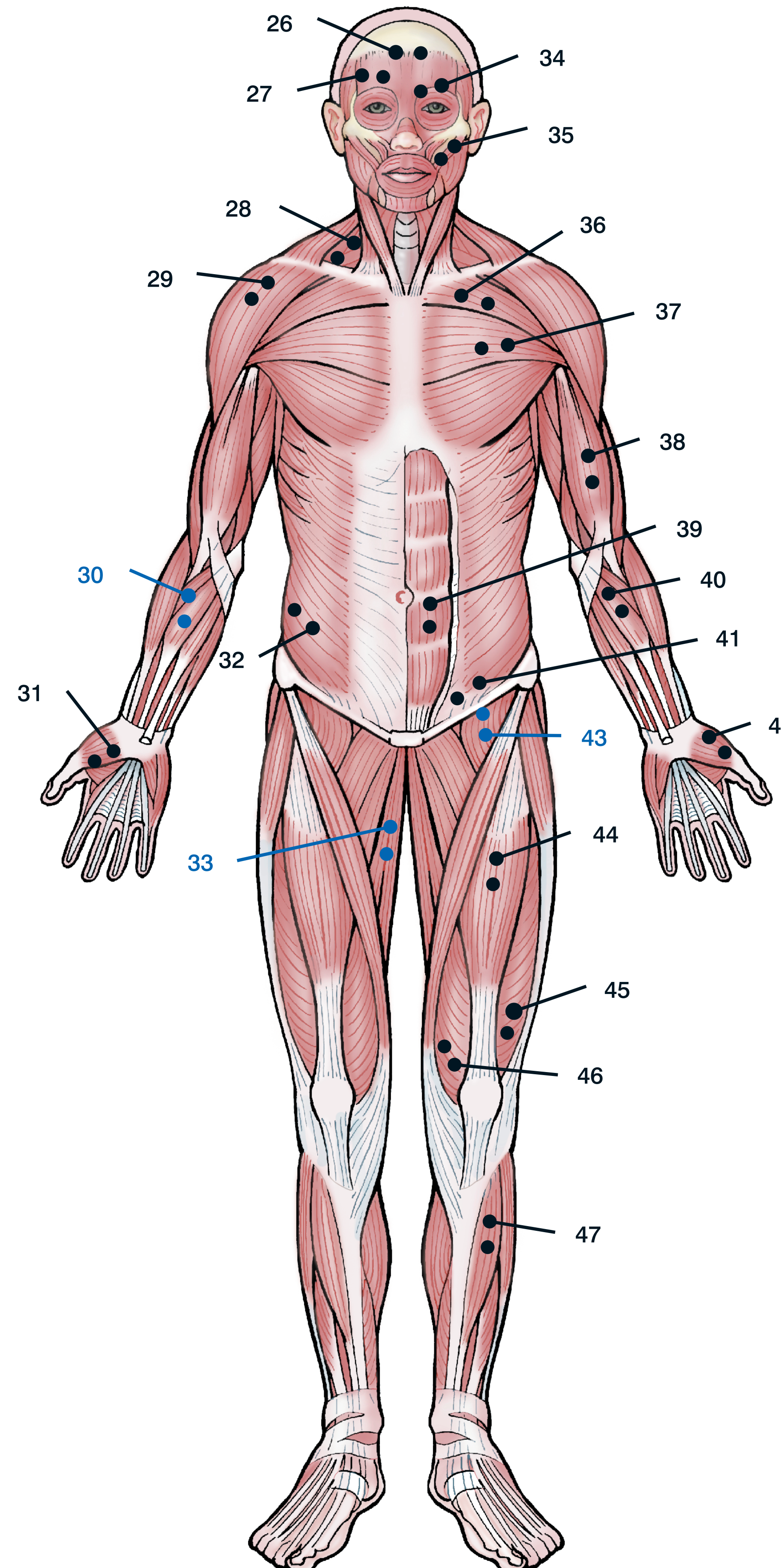

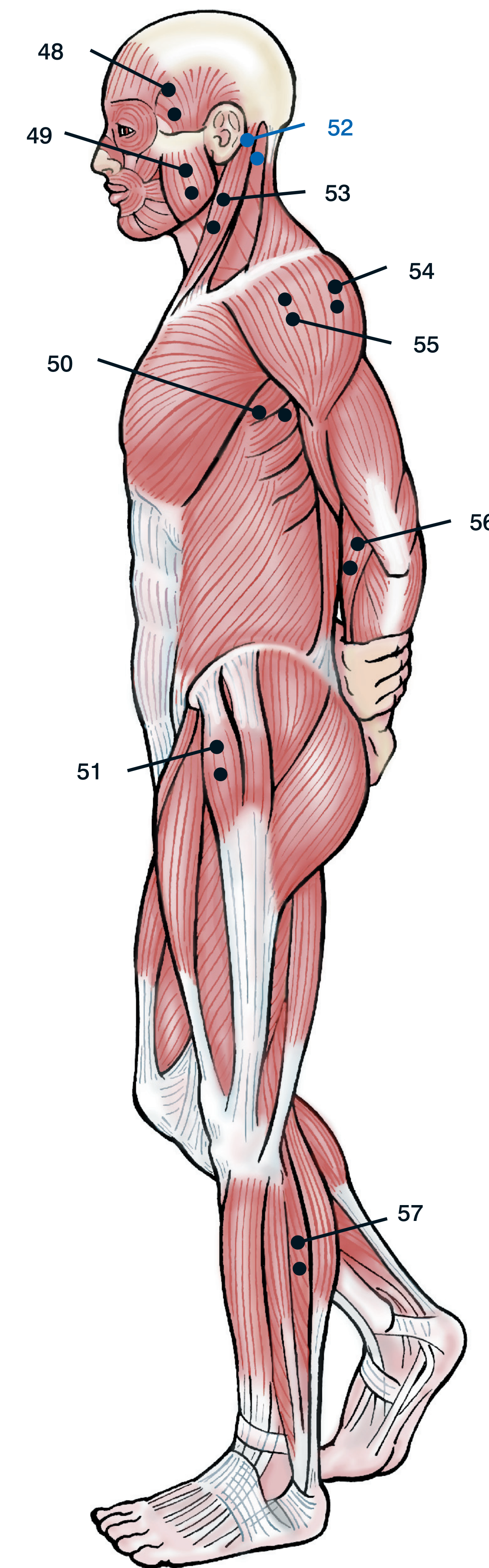

1. **Cervical Extensoren C4***
2. Trapezius pars desc.
3. Infrapinatus
4. Trapezius pars asc.
5. Triceps cap. lat.
6. Triceps cap. long.
7. Latissimus dorsi
8. **Unterarm-Extensoren***
9. Erector spinae L3
10. Multifidii
11. Gluteus Medius
12. Gluteus Maximus
13. Biceps femoris
14. Semitendinosus/membranosus
15. Gastrocnemius med.
16. Gastrocnemius lat.
17. Soleus
18. **Thorakale Extensoren T4***
19. Trapezius pars trans.*
20. **Thorakale Extensoren T8***
21. **Thorakale Extensoren T10***
22. **Thorakale Extensoren T12***
23. **Oberer Trapezius - Global***
24. **Cervico-thor. Strecker - Global***
25. **Dorsale Extensoren - Global***
26. Frontalis-obere Anteile
27. Frontalis
28. Scalenius
29. Deltoideus pars clav.
30. **Unterarm-Flexoren***
31. Flexor pollicis brevis
32. Obliquus ext. abdominis
33. **Hüftadduktoren***
34. Corrugator
35. Zygomaticus
36. Pectoralis major - pars clav.
37. Pectoralis major - pars stern.
38. Biceps brachii
39. Rectus abdominis
40. Flexor carpi radialis
41. Obliquus internus abd.
42. Abductor pollicis brevis
43. **Hüft-Flexorengruppe***
44. Rectus femoris
45. Vastus lateralis
46. Vastus medialis
47. Tibialis anterior
48. Temporalis anterior
49. Masseter
50. Serratus anterior
51. Tensor fascia latae
52. **Lat. Cervical-Extensoren***
53. Sternocleidomastoideus
54. Deltoideus pars spin.
55. Deltoideus pars acr.
56. Brachioradialis
57. Peroneus longus

